FIG. 1

WO 03/102920









		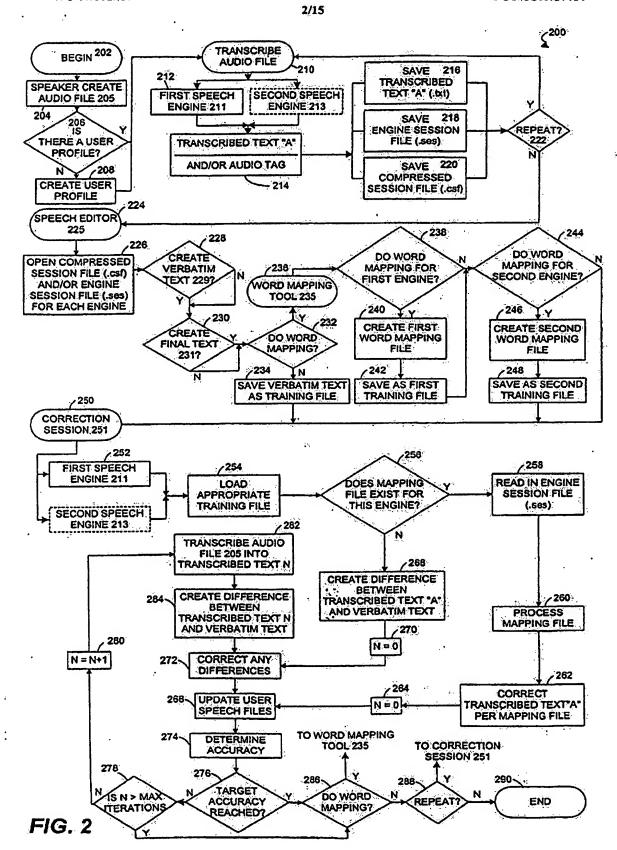  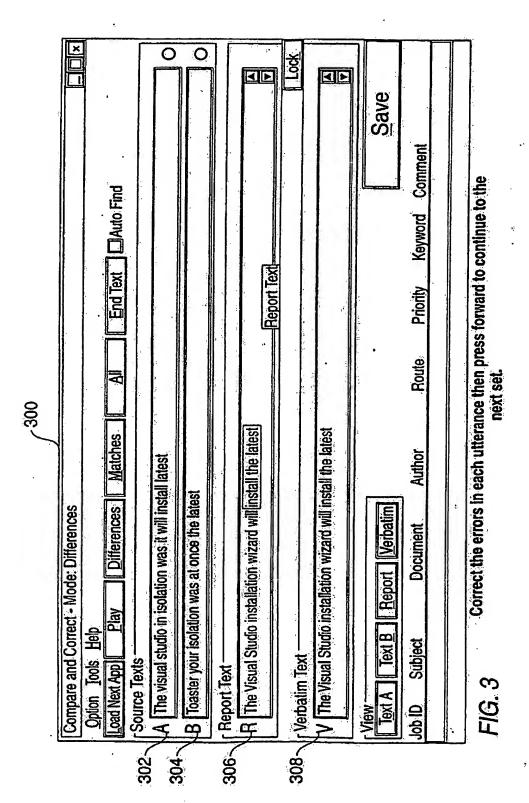 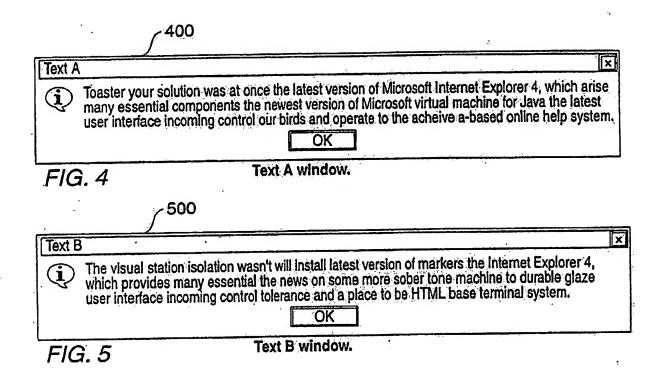 ccuracy CC	Smith. Smith. tere are prominent barking of nding and neighbors back to nding and neighbors back to the right line is clear. There is tumor. And the tunnel now it are the spine and shoulders. 6 weeks if it fights to.	Definal Text Definal Text Define Text Just and lateral History: pneumonia. Referring physician: Doctor Smith. Hart died as midy enlarged. There are prominent barking of the locked Laura Lund fields. Finding and neighbors back to residual and Loma or scarring. The right line is clear. There is	tumor. And the tunnel now it are the spine and shoulders. If weeks if it fights to. Ince for active in London.
		☐ Verbatim Text - 100.00% Accuracy ► 2	Just an History Referring Hart din the local residua no evid may ad Fallout Impres		Aick
10 TwoEnginesLoaded Edit View Options Tools Window Help	±	□Secondary Transcribed Text ////// □□x	Chest and lateral 610 604 History: Himalayan. Referring physician: Thatcher Smith. Heart size is midly enlarged. There are prominent marking of the left lower lung fields. Findings may represent residual pneumonia or scarring. The right lung is clear. There is no evidence for underfining tumor. Incidental note is made and degenerative changes are the spine in shelters. Follow-up chest and lateral and 46 weeks is advised. Impression: no definite evidence for actve pneumonia.	Transcribed Text	no evidence to for underfining tumor. And the tunnel now it may add degenerative changes are the spine and shoulders. Fallout South and lateral and 46 weeks if it fits to. Impression: no definite evidence for active in London.

WO 03/102920

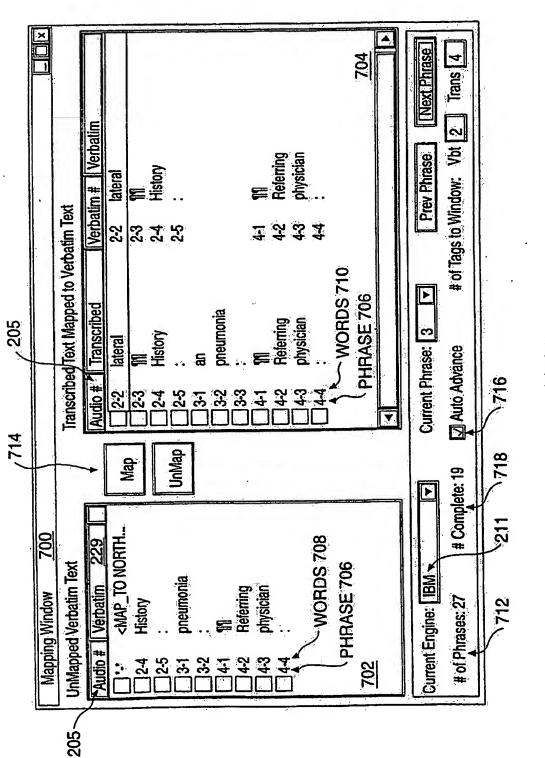

FIG. 7



		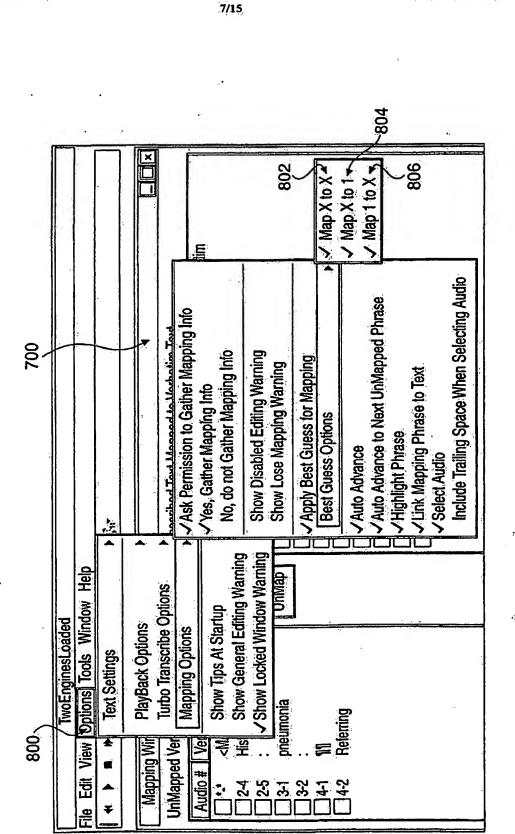 1		14 B B D B	Just and Alexal	History an amonth.	Rétairing physideini doctoirs met.	Rard died as midy entargad. There are prominent banking of the bocked Laura Limb Bekts. Furting and registrors back to residual and Lorinz or scarting. The digit line is dear. There is no evidence to for the state of the state	Falloud South and Interest and 46 weeks If it fits to.	Ampressions no definite evitance for active in Landon.	(12) Verbailin Teet - 100,00% Accuracy ////////////////////////////////////	₩ ₩ Ø \ Ø	्राया बाज बाज वाल	Kistory preumonia.	union from the first the f	not use as any transfer, increase primaring the towns there was clear than takes, minute and neighbors back to residual and forms or scanning. The fight like to clear. There is no evidence to farturning and the fight like to clear. There is no evidence to farturning and the fight like to clear.	Pilloud South and talenal and 46 weeks II II fights to.	ingression no definite evidence for active in London.				Kstarypheumonia	Referring physician Doctor Smith.	Hain ded as mbby enkaged. There are provident banking of the botted Laira Lund telks. Finding and neighbors best to exclose and Lenns or scoring. The right looks of dear. There is no evidence to for inderform lumin. And the furnel new it may and degenerables changes are the spine and shouldness. Fallout South and kiteral and 46 weeks if it lights to.	Impressions no définite evidence to active in Landon.	000002 Amarikkar Debke (Loguegrer, is (Yeald) tale Walter 11-16-5011
) 900 j	View Options Tools Window Help	U @	A Wapping Window [1 2 1 1	Fert Mapped to Verb	Aurio # Verbatim Aurio # Transcribed Verbatim # Verbatim	22 kiteral Map 22 kiteral 23 kiteral 24 kiteral 25 kiteral	Titudan Cott Kistory 2-4		Clear Referring Case	CAS Relating 42 Refetting CAS physician	•.			Ourent Ergine: [BIN76] Ourent Phrase [3 V] [Prev Phrase [MEILPERSE]] 1 of Phrases 27 Complete: 26 Cl. Auto Advance 6 of Tags to Window: Vol [2] Trans [4]	1115			History Brimalayan.	Petering physican Thatcher Singh		note is made and degenerable changes are the spire in shallers. Follow-up chest and alteral and 46 weeks is advised.		Retent	Hirl d	sadui, .	

()

10/516374

PCT/US03/17414

PROCESS 1000

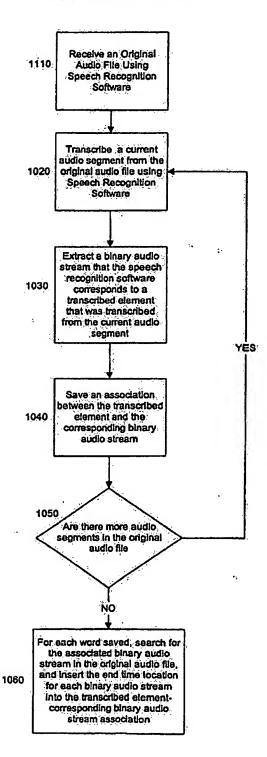

FIG. 10

FIG. 11

 $i \subseteq J^{k}$



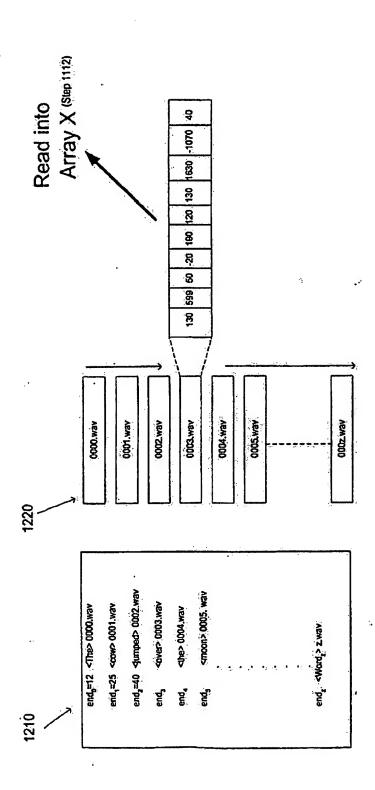

707 101



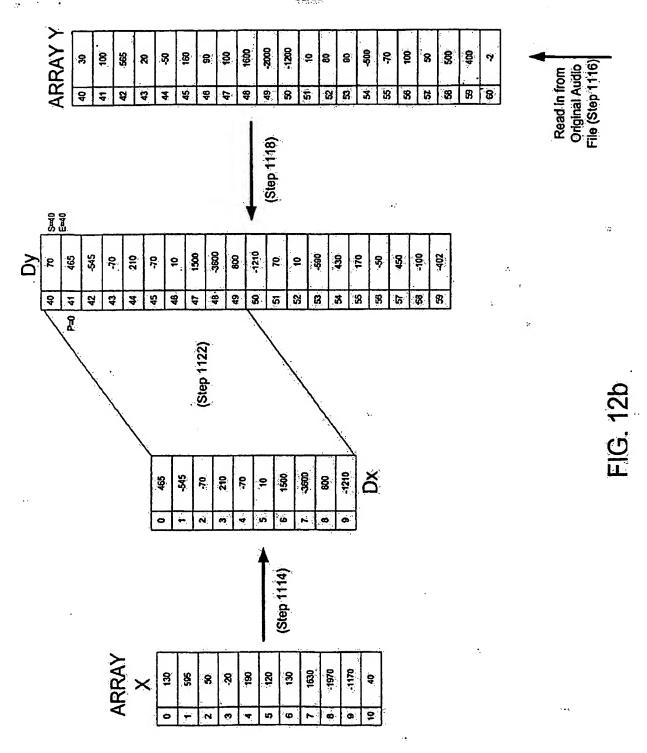

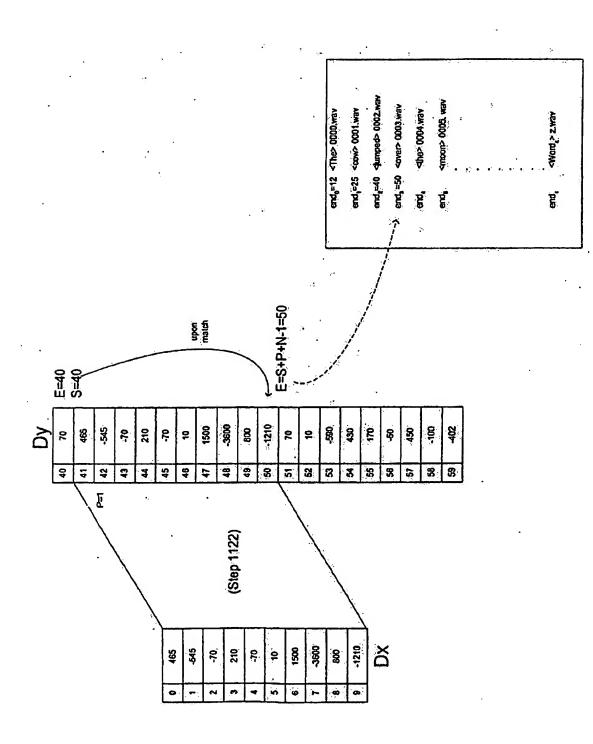

FIG. 12c

PCT/US03/17414

WO 03/102920

14/15

1306 by 2003, the number of people using interactive wireless devices will increase by more than five hundred% eccording to a parky Framingham, then Fitch's fith based ell can't find I D fee of cap off, an industry market and trand enalysts. Wireless can't cellular technology can change key element of clinicians workflow, improving outcomes to instent cap fast to clinical information and a fitting time by liberating Matt Fish retrieval per desktop all cap I P too all cap off after. Reaping the benefit will require tough and now for a current profit to ensure that wireless technology if the right solution and to determine the most suitable for often. When the function and youthful that are considered first, benefit will follow. Progress toward personal health records will accelerate with increased upper cave internet use. When patient can build end manage their personal health records, configurity of care will improve, efficient fuel increase; and patients will become more active in managing their help and their health information. From organizations already offer personal health records developed around familiar interface lifts. For example, HEALTH ALL CAP ON THE FEE PETE ARE ALL CAPS OF A DECADE TECHNOLOGY INC. Transcribed Text (CSUSA Session EngquaVS-2.cs11 - 75.702 Accuracy by 2003, the number of people using interactive wireless devices will increase by more than 700 percent according to a park a filtration. MA based ON tiny the See OFF, and industry markets and trends enalysis. Wireless and callular technology can change key elements of clinical are workflow, improving outcomes to instant access to clinical information and saving time by liberating message retrieval from deaktop ON PC OFF lowercase assets. Reaping these benefits will require tough analysis of current processes to and share that windless technology is the light solution and to determine the most suitable systems. When functioning and usefulness are considered first, and if it will follow. Progress toward personal health records will accelerate with increased uppercase internet usa. When patients can build only and manage their personal health records, continuity of care will improve, in active and managing their health and their health information. Some or Stranscribed and around familiar interfaces. For example, uppercese health ON See P. I Frankahen

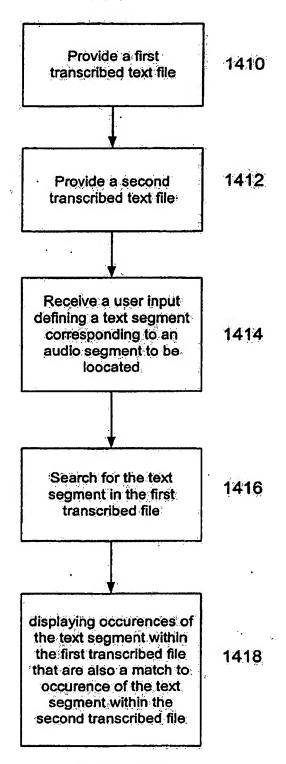

FIG. 14